

Research

Corresponding authors

Nicole Mendez, BS

MD Candidate

Rutgers New Jersey Medical School

90 Bergen Street, PO Box 1709

Newark, NJ 07103, USA

Tel. 201-851-2052

E-mail: nmendez924@gmail.com

Albert S. Khouri, MD

Program Director

Ophthalmology Residency

Associate Director, Glaucoma Division

Rutgers New Jersey Medical School

90 Bergen Street, PO Box 1709

Newark, NJ 07103, USA

Tel. 848-248-8485

E-mail: albertkhouri@hotmail.com

Volume 1 : Issue 4

Article Ref. #: 1000DROJ1114

Article History

Received: July 1st, 2015

Accepted: August 17th, 2015

Published: August 18th, 2015

Citation

Mendez N, Kommana S, Wu L, Padgaonkar P, Szirth B, Khouri AS. Use of high resolution digital retinal imaging in the early detection of retinopathy in type 1 diabetes. *Diabetes Res Open J*. 2015; 1(4): 79-83. doi: [10.17140/DROJ-1-114](https://doi.org/10.17140/DROJ-1-114)

Copyright

©2015 Mendez N, Khouri AS. This is an open access article distributed under the Creative Commons Attribution 4.0 International License (CC BY 4.0), which permits unrestricted use, distribution, and reproduction in any medium, provided the original work is properly cited.

Use of High Resolution Digital Retinal Imaging in the Early Detection of Retinopathy in Type 1 Diabetes

Nicole Mendez^{1*}, Sumana Kommana¹, Lesley Wu¹, Pooja Padgaonkar¹, Ben Szirth² and Albert S. Khouri^{3*}

¹Rutgers New Jersey Medical School, 90 Bergen Street, PO Box 1709, Newark, NJ 07103, USA

²Director, Tele-Ocular Program, Institute of Ophthalmology and Visual Science, Doctors Office Center, Suite 600, Rutgers, The State University of New Jersey, New Jersey Medical School, 90 Bergen Street, Newark, NJ 07103, USA

³Program Director, Ophthalmology Residency, Associate Director, Glaucoma Division, Rutgers New Jersey Medical School, 90 Bergen Street, PO Box 1709, Newark, NJ 07103, USA

ABSTRACT

Background: Type 1 Diabetes Mellitus is one of the most common endocrine and metabolic conditions worldwide, affecting nearly half a million children under the age of 15 years with an anticipated rise in incidence of 4%. The ocular complications of type 1 diabetes can be blinding and thus, inflicting catastrophic consequences on quality of life. In this disease, the greatest impact in the prevention of vision loss comes from early detection and treatment.

Methods: Retinal screening was performed to capture both right and left eyes of children as young as 5 years of age. A Canon CR-2 Plus AF (Tokyo, Japan) non-mydratic retinal camera with a CMOS chip, a resolution of 18 megapixel and an ISO setting of 400 (range available is from 200 to 6400 ISO) in sensitivity was used for these images. Image management used was *image SPECTRUM V5* (Canon USA, Irvine, CA), a postcapture imaging software that automatically separated a color image into three (3) monochromatic images; namely blue, green and red, to help visualize the nerve fiber layer, the retinal layers as well as the choroid, respectively.

Results: In subjects with positive findings (mild diabetic retinopathy), retinal pathology was noted on digital imaging and involved retinal hemorrhages and vascular changes consistent with microaneurysms. Severe nonproliferative diabetic retinopathy was detected in one 20-year-old subject. One subject presented with cataract. Subjects with a positive finding were counseled and a referral to an ophthalmologist was recommended.

Conclusions: Non-mydratic retinal imaging used in mass screenings can help identify the early retinal changes and advance the management and care of patients with diabetic retinopathy. Improvements in digital imaging software and the ability to perform telemedicine from remote locations, can aid eye health care providers in the detection and isolation associated with various levels of retinopathy.

KEYWORDS: Retinopathy; Microaneurysms; Type 1 diabetes; Cataract.

ABBREVIATIONS: FFL: Friends for Life; RGB: Red, Green, and Blue.

INTRODUCTION

Type 1 diabetes may be considered one of the most common endocrine and metabolic conditions worldwide, affecting nearly half a million children under the age of 15 years.¹ Roughly 80,000 new cases involving patients younger than 15 years are added every year and an anticipated rise in incidence of 4% may be expected.²⁻⁴ Best estimates are that between the ages of 15 to 25 years, another half a million young individuals are likely to have type 1 diabetes.

The ocular complications of type 1 diabetes can be blinding. Blindness in the younger population inflicted with type 1 diabetes can have lifelong, catastrophic consequences on quality of life, ability to live independently, education, productivity and longevity. In considering a worldwide distribution, one quarter of children with type 1 diabetes live in Europe, while 23% live in Southeast Asia. North America and the Caribbean represent roughly 19% of cases.⁵ China, with a population of 1.3 billion, is also experiencing a rise in type 1 diabetes with an incidence of 0.59 per 100,000 persons per year.¹ This number may appear deceptively low when compared to that of the European countries; however, it is staggering when taking into consideration the total population of the country. In viewing mortality rates, children residing in high-income countries afflicted with the disease, have a mortality rate doubled than that of their counterparts without the disease.⁶ In Sudan, the mortality rate is 42.6 deaths per 100,000⁷ as compared to 0.63 deaths per 100,000 in the same age group of children living in the United States.⁸

Early detection of diabetic eye disease can lead to early treatment and prevention of this vision loss. The purpose of this study was to assess the feasibility of performing large-scale screenings of children with type 1 diabetes and their accompanying families using a non-mydratic digital camera. In utilizing this technology, we integrated high resolution capturing devices; as well as, digital post-processing imaging as part of an efficient screening protocol. Further evaluations of this process included auto refraction, visual acuity, intraocular pressures and Spectral Domain-OCT analysis.

MATERIALS AND METHODS

Retinal screening was performed during the annual Friends for Life (FFL) Conference in Orlando, Florida between July 1 and July 6, 2014. Friends for Life is the largest association dedicated to educating children with type 1 diabetes and their families on all aspects of the disease. In addition to providing families with the most advanced knowledge in diabetes care, FFL offers education regarding eye health and a respective retinal screening to all children with type 1 diabetes.

The screening program captured both right and left eyes of children as young as 5 years of age without the use of mydratic agents. All images were captured in a dimly lit room at a level of 125 candelas. Retinal screening was performed utilizing a Canon CR-2 Plus AF (Tokyo, Japan) non-mydratic retinal camera with a CMOS chip, a resolution of 18 megapixel and an ISO setting of 400 (range available is from 200 to 6400 ISO). The CR-2 Plus AF has a 45-degree field of view and minimum pupillary dilation of 3.3 mm that enables multiple images to be stitched together to increase the field of view of the posterior pole from 45 degrees to 110 degrees. We used the autofocus function of the Canon CR-2 Plus AF; as well as, the auto capture (with blink detection preventing unintentional capture). To improve imaging quality, we made use of the auto exposure feature that resulted in consistent, good color (hue); as well as, good

overall exposure and balance of all captured images. It has been well documented that a static image, such as a retinal photograph (Figure 1A), has a higher sensitivity in pick-up rate for evidence of retinopathy as seen in Figure 1B; as patients tolerate better a single flash than continuous bright light from an indirect ophthalmoscope.⁹⁻¹¹ Furthermore, with high-resolution digital imaging, it becomes possible to separate specific layers of the posterior pole.

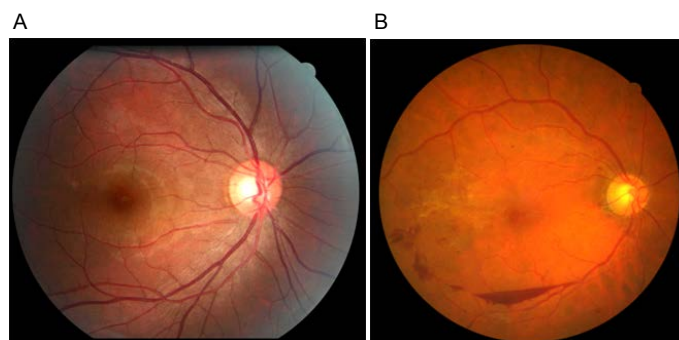

Figure 1: A. Healthy, retinal view at an angle of 45 degrees. B. View of the posterior pole demonstrating retinal hemorrhages of a subject with DM1.

A typical color image is composed of Red, Green, and Blue (RGB) light. All images were postcapture-processed using a proprietary software, *image SPECTRUM V5* (Canon USA, Irvine, CA, USA) that met all FDA as well as HIPAA regulation standards. The postcapture imaging software automatically separates a color image into 3 monochromatic images highlighting the area of the retinal layers (green channel at about 550 nm) of a subject with diabetic retinopathy findings (Figures 2A, 2B and 2C). Figure 2D illustrates a fundus auto-fluorescence of the same eye, highlighting retinal hemorrhages and masking the exudates seen in other modalities as seen in Figures 2A, 2B and 2C.

In the search for evidence of diabetic retinopathy, using a green (red free image), monochromatic channel postcapture, increases the image contrast and can highlight small dot hemorrhages that can otherwise be missed. RGB allows a visual representation of where the event is happening; for example, if there is a retinal hemorrhage, it will be best seen in the G channel, thus confirming retinopathy. Another post-processing filter used in screening for retinopathy is called Emboss. This pre-set monochromatic filter allows us to observe the captured retinal image in 3D, topographical view of the green layer of the retina at 550 nm (Figure 2C). Retinal auto-fluorescence is another area of interest in ocular imaging that looks specifically for lipofuscin. We used auto-fluorescence imaging to determine if small changes associated with retinopathy could be visualized. Subjects with a positive finding (mild diabetic retinopathy) were counseled and a referral to an ophthalmologist was recommended.

RESULTS

One hundred and fifty eight children with type 1 diabetes underwent retinal screenings throughout the 2014 Annual

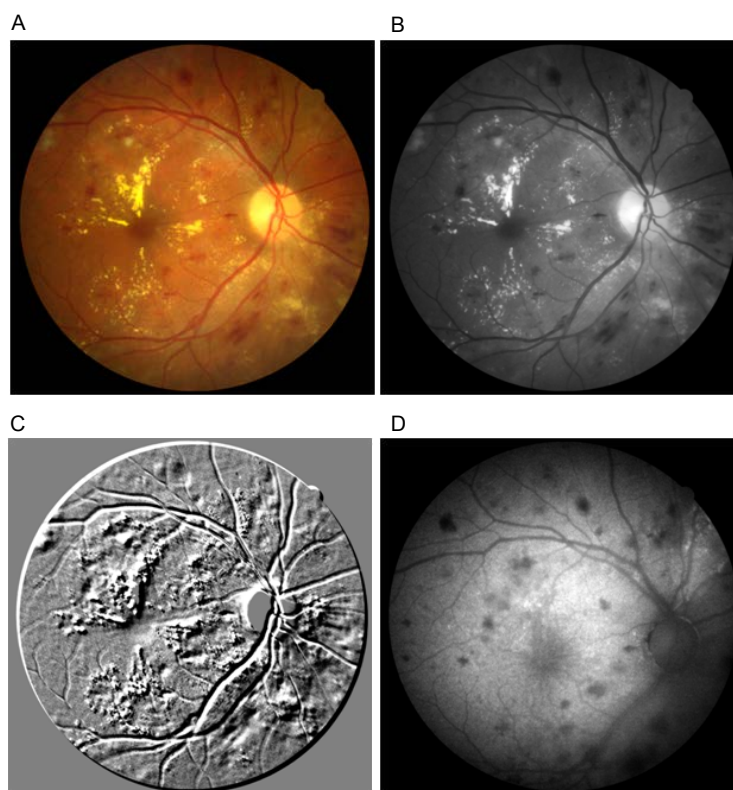

Figure 2: A. Color photo of patient with diabetic retinopathy and posterior pole exudates. B. Monochromatic view of red free extraction of color image. C. Topographical view of retina demonstrating 3D-like view of the retina with retinopathy and exudates. D. Fundus Auto-Fluorescence image demonstrating retinal hemorrhages and masking macular exudates.

Meeting of “Friends for Life”. The children ranged from 5-30 years of age, with a mean age of 14 years. Seventy nine percent (79%) of the children were Caucasians, with twenty-one (21%) reported as “Other Race” and 56% were females. Duration and HbA_{1c} were self-reported, with a mean of 7.8 years (range 0.4 to 25 years) and 7.9%, respectively. Visual acuity was 20/20 for 57% of the right eye and 61% for the left eye. Table 1 provides patient demographics along with clinical characteristics of the screened population. Our success rate for artifact-free images was 92% for all screened children and a 5% pick-up rate was found for early signs of diabetic retinopathy in this population.

In subjects with positive findings, retinal pathology was noted on digital imaging and involved retinal hemorrhages and vascular changes consistent with microaneurysms. No subjects presented with proliferative diabetic retinopathy and one subject presented with a cataract.

DISCUSSION

The Friends for Life organization prides itself on several objectives; one of which is to connect families with one another, while educating them on the nature of type 1 diabetes and how to prevent its complications. The complications of type 1 diabetes are caused, but not limited to, duration or onset of diabetes, poor control of glucose levels (H_{1c}) and a combination

of poorly controlled HbA_{1c} and high blood pressure (Figures 3A and 3B).

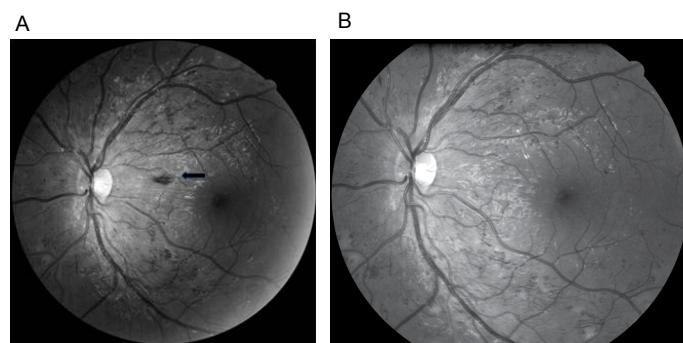

Figure 3. Retinal images of DM1 left eye. A. Complications of DM1 due to a combination of poorly controlled H_{1c} and high blood pressure with associated flame hemorrhages. B. Result of improved control of H_{1c} and high blood pressure three weeks post screening.

Routine, yearly retinal exams are performed to help manage and educate children and their families to maintain healthy retinas. Advanced imaging technologies permit us to utilize high resolution digital imaging to enable analysis of various layers of the retina and determine the health of the nerve fiber layer, retinal layers and the choroid. With diabetes, our primary interest lies in the retinal layer best visualized in the green (red free) layer. As the initial image resolution of the Canon CR-2 Plus AF is 18 Mp, when separating the layers into RGB, one is left with 3 images with resolutions of roughly 6 Mp each.

Race	
White	79%
Other	21%
Age (y)	
Mean	14
Range	5 to 30
Gender	
Male	44%
Female	56%
Duration of DM1 (y)	
Mean	7.8
Range	0.4 to 25
Visual Acuity	
Right	(20/20) 57%
Left	(20/20) 61%

Table 1: Patient demographics and clinical characteristics.

This allows us to best observe changes which could be missed with lower resolution. In addition, when performing auto-fluorescence imaging (that does not require the injection of sodium fluorescein to the subject), we have been successful in identifying new areas of retinopathy not yet visible in baseline color retinal imaging as demonstrated in Figure 2D. The inability to determine an imaging technology as a gold standard presented as a limitation to our study. However in future studies, confirmation through office physical examination can be performed.

Although a gold standard for imaging technology has not been determined, these emerging technologies assist in an early diagnosis and are made readily available to patients and their families throughout the event.

CONCLUSION

Ocular complications associated with type 1 diabetes post +/- 12 years of onset of the disease may include: diabetic retinopathy, macular edema and cataracts if left unchecked. With the prevalence of diagnosis at a young age, type 1 diabetic patients can experience vision complications by the time the child is a teenager. Duration of the disease, poor glycemic control, elevated blood pressure and sedentary life style all pose as risk factors to retinopathy that if left unchecked, can lead to vision loss and even blindness. The purpose of yearly exams as recommended by the American Academy of Ophthalmology,¹² the American Academy of Optometry,¹³ as well as, the American Diabetic Association¹⁴ is to detect early ocular changes.

Retinal imaging used in mass screenings can help identify early retinal changes; as well as, aid in the management and care of retinas demonstrating changes associated with diabetes. Advances in digital imaging software can assist eye health care providers in the detection and isolation of ocular events. Remote reading centers can use advanced imaging tools to best isolate and detect subtle changes easily missed in early signs of retinopathy. In our experience, use of both remote telemedicine and high resolution imaging systems, with associated software management systems, can greatly aid in the intervention and maintenance of the patient's ocular care. Thus, early detection is pivotal in the management of and in maintaining vision and quality of life for children with type 1 diabetes.

CONFLICTS OF INTEREST

The authors declare that they have no conflicts of interest

CONSENT

Consent was obtained at the time of examination.

REFERENCES

1. International Diabetes Federation. Diabetes Atlas, 5th ed. IDF. Brussels, Belgium, 2011.
2. Tuomilehto J, Virtala E, Karvonen M, et al. Increase in incidence of insulin-dependent diabetes mellitus among children

in Finland. *Int J Epidemiol*. 1995; 24: 984-992. doi: [10.1093/ije/24.5.984](https://doi.org/10.1093/ije/24.5.984)

3. Gardner SG, Bingley PJ, Sawtell PA, et al. Rising incidence of insulin dependent diabetes in children aged under 5 years in the Oxford region: time trend analysis. The Bart's Oxford Study Group. *BMJ*. 1997; 315: 713-717. doi: [10.1136/bmj.315.7110.713](https://doi.org/10.1136/bmj.315.7110.713)

4. Dahlquist G, Mustonen L. Analysis of 20 years of prospective registration of childhood onset diabetes time trends and birth cohort effects. Swedish Childhood Diabetes Study Group. *Acta Paediatr*. 2000; 89: 1231-1237. doi: [10.1111/j.1651-2227.2000.tb00741.x](https://doi.org/10.1111/j.1651-2227.2000.tb00741.x)

5. Guariguata L. Estimating the worldwide burden of type 1 diabetes. *International Diabetes Federation*. 2011; 6-8.

6. International Diabetes Federation. Diabetes Atlas, 3rd ed. IDF. Brussels, Belgium, 2007.

7. Elamin A, Altahir H, Ismail B, Tuvemo T. Clinical pattern of childhood type 1 (insulin-dependent) diabetes mellitus in the Sudan. *Diabetologia*. 1992; 35: 645-648.

8. Nishimura R, LaPorte RE, Dorman JS, et al. Mortality Trends in Type 1 Diabetes: The Allegheny County (Pennsylvania) Registry 1965-1999. *Diabetes Care*. 2001; 24: 823-827. doi: [10.2337/diacare.24.5.823](https://doi.org/10.2337/diacare.24.5.823)

9. Harding SP, Broadbent DM, Neoh C, White MC, Vora J. Sensitivity and specificity of photography and direct ophthalmoscopy in screening for sight threatening eye disease: the Liverpool Diabetic Eye Study. *BMJ*. 1995; 311(7013): 1131-1135.

10. Griffith, SP, Freeman WL, Shaw CJ, et al. Screening for diabetic retinopathy in a clinical setting: a comparison of direct ophthalmoscopy by primary care physicians with fundus photography. *J FamPract*. 1993; 37(1): 49-56.

11. Lin DY, Blumenkranz MS, Brothers RJ, Grosvenor DM. The sensitivity and specificity of single-field nonmydriatic monochromatic digital fundus photography with remote image interpretation for diabetic retinopathy screening: a comparison with ophthalmoscopy and standardized mydriatic color photography. *Am J Ophthalmol*. 2002; 134(2): 204-213. doi: [10.1016/S0002-9394\(02\)01522-2](https://doi.org/10.1016/S0002-9394(02)01522-2)

12. American Academy of Ophthalmology Preferred Practice Patterns Committee. Preferred Practice Pattern[®] Guidelines. Diabetic Retinopathy. San Francisco, CA, USA: American Academy of Ophthalmology. Available from: www.aao.org/ppp 2014.

13. American Optometric Association. Eye Care of the Patient with Diabetes Mellitus. St. Louis, MO, USA: 2014 American

Optometric Association. Available from: <http://www.aoa.org/Documents/EBO/EyeCareOfThePatientWithDiabetesMellitus%20CPG3.pdf>

14. American Diabetes Association. Standards of medical care in diabetes-2013. *Diabetes Care*. 2013; 36(Suppl 1): S11-S66. Available from: http://care.diabetesjournals.org/content/26/suppl_1/s99/T1.expansion.html

SUGGESTED READINGS

1. Secrest AM, Becker DJ, Kelsey SF, et al. All-cause mortality trends in a large population-based cohort with long-standing childhood-onset type 1 diabetes. *Diabetes Care*. 2010; 33: 2573-2579. doi: [10.2337/dc10-1170](https://doi.org/10.2337/dc10-1170)

2. DIAMOND Project Group. Incidence and trends of childhood Type 1 diabetes worldwide 1990-1999. *Diabet Med*. 2006; 23: 857-866. doi: [10.1111/j.1464-5491.2006.01925.x](https://doi.org/10.1111/j.1464-5491.2006.01925.x)