

Original Research

Papillary Microcarcinoma of Thyroid in Resected Benign Multinodular Goiters Shows Correlation with Weight of the Specimen

Shamsul Hadi, MBBS, MPhil^{1*}; Mohammad M. Khan, MBBS, MPhil¹; Mehwish Waris, BDS, MPhil¹; Quaratul Ain, MPhil¹; Hafiza M. Shahzadi, MPhil¹; Nasuhi E. Aydin, MD²; Gyan P. Bajgai, MDS³; Mahid Iqbal, MD⁴

¹Department of Pathology, PMC, Peshawar, Pakistan

²Department of Pathology, Izmir Katip Celebi University, Izmir, Turkey

³Department of Dentistry, Jigme Dorji Wangchuck National Referral Hospital, Thimphu, Bhutan

⁴Department of ENT, Saidu Group of Teaching Hospital (SGTH), Swat, Pakistan

*Corresponding author

Shamsul Hadi, MBBS, MPhil

Senior Medical Officer, Saidu Group of Teaching Hospital, Swat, Pakistan; E-mail: srgshams82@gmail.com

Article information

Received: January 20th, 2021; Revised: February 19th, 2021; Accepted: March 18th, 2021; Published: March 23rd, 2021

Cite this article

Hadi S, Khan MM, Waris M, et al. Papillary microcarcinoma of thyroid in resected benign multinodular goiters shows correlation with weight of the specimen. *Pathol Lab Med Open J*. 2020-2021; 3(1): 10-16. doi: [10.17140/PLMOJ-3-110](https://doi.org/10.17140/PLMOJ-3-110)

ABSTRACT

Introduction

The thyroid cancer in Pakistan is accountable for 1.2% cases of all cancers. Earlier information from Pakistan showed papillary thyroid carcinoma (PTC) to comprise 57-89% of all thyroid malignancies. As per World Health Organization (WHO), papillary microcarcinoma of thyroid (PMCT) is a small area of malignant transformation measuring up to 1 cm or less being defined by WHO, that is currently being diagnosed more often than the past. Albeit small, they have the capability of metastasizing to regional lymph node and may disappear after metastasis.

Objective

To evaluate the prevalence of PMCT in benign multinodular goiter in thyroidectomy specimens.

Materials

The study was performed in Histopathology Laboratory of Peshawar Medical College, where 32 specimens of multinodular goitre (MNG) patients were received from its affiliated hospitals. The patients' details were obtained from the hospital records. The specimens were closely examined for the presence of suspicious foci both grossly and microscopically. Results obtained were recorded and data was analyzed statistically.

Results

All the 32 specimens of the patients were thyroids. The results show a predominance of female patients in surgically resected MNGs with a relatively low incidence of neoplastic transformation. Our study reported two cases of PMCT and both were from different age groups, one was below 25-years and the other was 48-years. Patients mean age was 38.63-years with a SD±12.95-years. The size and weight of the samples varied. The mean of weight was 206.31±304.50 grams, which is due to the reason that many outliers were noted in weight category.

Conclusion

In thyroid excisions the weight of the excised specimen holds much great importance in determination/diagnosis of the disease. The risk of malignancy is higher in MNG compare to solitary nodules. The prevalence of PMCT (6.25%) are higher in smaller nodules is compare to PTC (3.12%). Furthermore, the fact that our both PMCTs occurred in total thyroidectomy specimens cautions us for their prudent assessment both in gross and histopathological levels.

Keywords

Papillary microcarcinoma thyroid; Multinodular goiter; Thyroidectomy.

INTRODUCTION

Practically, every old simple goiter changes into multi-nodular goiter.¹ Extreme thyroid enlargement is mainly produced by multi-nodular goiter and is more commonly mistaken for tumor

than any other variety of thyroids illness. Neoplastic alteration may occur in these hyperplastic places which are very tiny and can be missed by pathologists in slides stained with routine methods.²

The incidence of thyroid carcinoma has increased in re-

cent years due to improvement in diagnostic techniques, e.g. an increase in fine needle aspiration cytology (FNAC) and radiology procedures like ultrasound, computed tomography (CT)-scan and magnetic resonance imaging (MRI).¹ The thyroid cancer in Pakistan is accountable for 1.2% cases of all cancers.^{3,4} Earlier information from Pakistan showed PTC to comprise 57-89% of all thyroid malignancies.^{3,4} Unfortunately, recent data for thyroid malignancies papillary microcarcinoma of thyroid (PMCT) in Pakistan is not available, but most probably the small tumors might have been picked up incidentally in employment health screening or using imaging studies for other medical conditions. Unlike western world the healthcare system in Pakistan does not have a proper thyroid screening program.⁵⁻⁷ PMCT is considered to be the most common type of papillary carcinoma in the USA.^{1,2} The PMCT is defined as a tumor one (1) cm or less, that is generally found incidentally on histopathologic examination after thyroidectomy.⁸ It is basically discovered by vigilant assessment of removed thyroid specimens.¹ The identification of PMCT in thyroid surgical pathology specimens ranges from 1-24% in one series and in 6-36% of autopsy specimens in another study.^{9,10} PMCT is increasing in all age groups and in the United States it is more common after 45-years.¹¹ This change linking age and frequency have vital prognostic and management options.¹¹

MATERIALS AND METHODS

It is a prospective cross-sectional study carried out in the Histopathology Section of Pathology Laboratory, PMC Peshawar, Pakistan. The demographic details of patients were recorded on a pre-designed proforma. Most of the cases belonged to Peshawar, NW Tribal region, and refugee from Afghanistan, mostly these people are affected from bomb blasting and mining, they belong to mountain regions where iodine deficiency is common.¹² The specimens were fixed in 10% buffered formalin immediately after thyroidectomy procedure. Sampling technique used was a consecutive convenient method. The duration of the study was from June 2018 to May 2019. All microscopically suspicious areas for PMCT in thyroidectomy specimens received in PMC histopathology laboratory were considered for the study. Ethical approval to conduct the study was obtained from the Board of Advanced Studies and Research (BASR), Riphah International University Islamabad in its 25th Meeting held on 18th October 2018.

Inclusion Criteria

Microscopically suspicious areas for PMCT in thyroidectomy specimen received in PMC Histopathology Laboratory, Varanasi, Uttar Pradesh.

Exclusion Criteria

1. Tru-Cut biopsies.
2. Fine needle aspiration cytology (FNAC) specimens of thyroid.

Recording Data

The observation and results were also recorded in tabulated form to compare percentage of different variables.

Data Analysis

Statistical analysis was performed using the statistical package for social sciences (SPSS) version 22 statistical program. Statistical results are given as mean and standard deviation for continuous variables. Difference between positive and negative status was analyzed for statistical significance by using Fisher's exact test. Fisher's exact test is applied where cells have 5 or less counts.¹³⁻¹⁵ Probability value $p \leq 0.05$ are considered statistically significant (Tables 1 to 4).

Age group: The patients were divided into following age groups:

- 1-20-years
- 21-40-years
- 41-60-years
- 61-years and above

Table 1. Age Groups

S.No.	Age Group	Frequency n=Number	Percentage (%)
1	1-20	3	9.37
2	21-40	18	56.2
3	41-60	9	28.12
4	>61	2	6.25
Total		32	100

Above table shows age group distribution in which in the group two and three maximum numbers of specimen received in our setup

Table 2. Histopathological Diagnosis

Histopathological Diagnosis	Frequency n=Number	Percentage (%)
MNG	28	87.5
PMCT	2	6.25
PTC	1	3.12
FA	1	3.12
Total	32	100

Table 3. Relationship of Age Group with Histopathological Diagnosis

Age Group (Years)	Histopathological Diagnosis	Frequency (N)	Percentage (%)
1 - 20	MNG	2	6.25
	FA	1	3.125
21 - 40	MNG	16	50.00
	PMCT	1	3.125
41 - 60	MNG	8	25.00
	PTC	1	3.125
	PMCT	1	3.125
Total		32	100

Above table shows both PMCT in different age group

Table 4. The Specimen Weight Group was also Crosses Tabbed after Stratification and Results

Specimen Weight Group	Specimen Type	Frequency (N)	Percentage (%)
0-50	MNG	2	66.7
	PMCT	1	33.3
	Total	3	100
51-100	MNG	11	84.6
	PMCT	1	7.7
	FA	1	7.7
	Total	13	100
101-150	MNG	5	83.3
	PTC	1	16.7
	Total	6	100
151-200	MNG	4	100.0
>201	MNG	6	100.0

Above table shows both PMCT in MNG specimens in both were smaller MNG accordingly

Figure 1. Specimen Weight Distributions

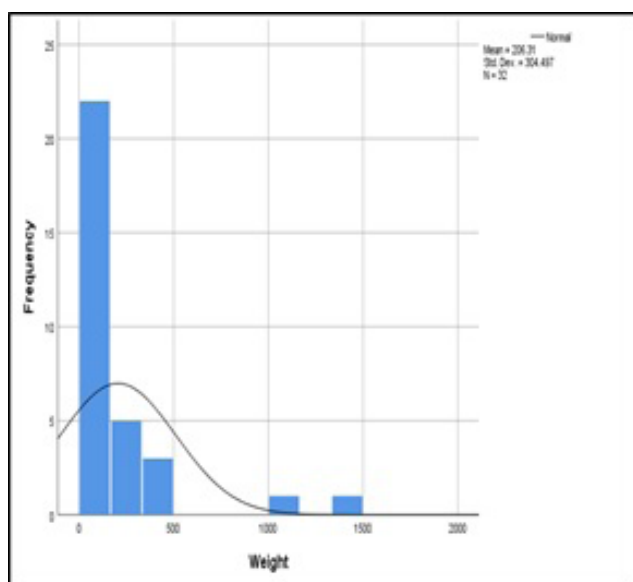

Figure 2. Age Distribution (Histogram)

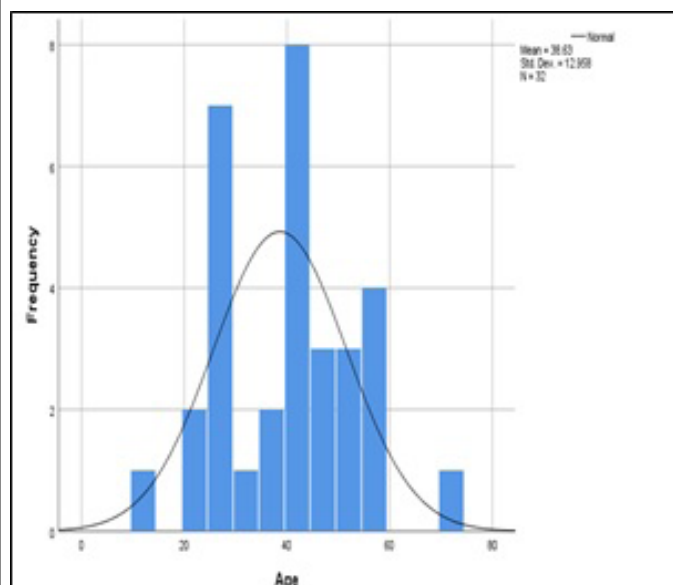

Figure 3. Histology Microscopically PTC Comprised of Papillae Lined by Neoplastic Follicular Epithelium. The Lining Epithelium Showed Nuclear Atypia, Overlapping, Inclusions and Clear Nuclei (figure-PTC). Figure-A shows Papillae Encircle (red Arrow) Nuclear Clearing (black arrow) and Chromatin



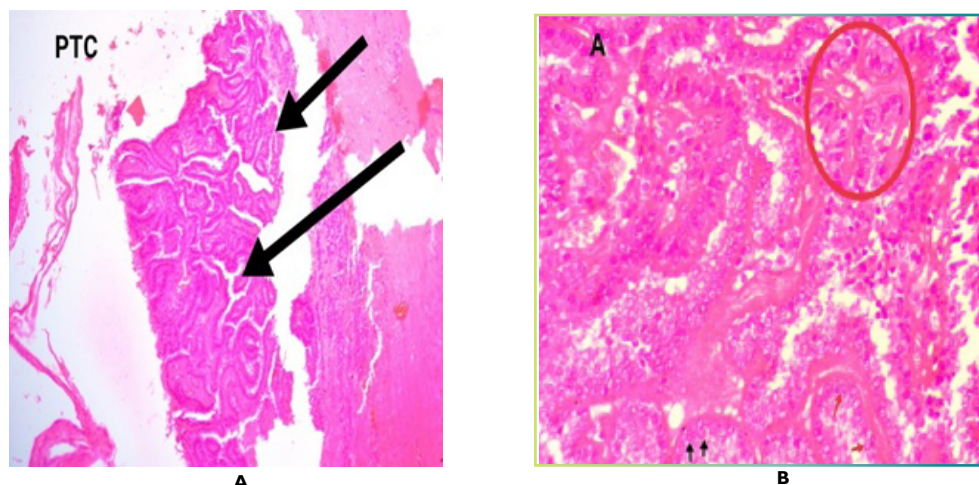

RESULTS

A total number of 72 total/subtotal thyroidectomy specimens were received in the Histopathology Department of PMC, Pakistan from June 2018 to May 2019. Out of these, 32 specimens showing suspicious foci for malignancy on gross/microscopic examina-

tion were selected for this study. Results shows maximum numbers MNG in younger population of KP. Both PMCT in different age group in both were in smaller multinodular goiter (MNG) specimens. The mean age in this study was 38.63 ± 12.95 -years (Figures 1 to 6).

Figure 4. Psammoma Bodies could also be seen Arrow Shows Papillae Surrounded by Normal Thyroid Tissue. Arrow 1 shows Focal Hemorrhages Arrow 2 Normal Thyroid Tissue and Arrow 3 Papillae

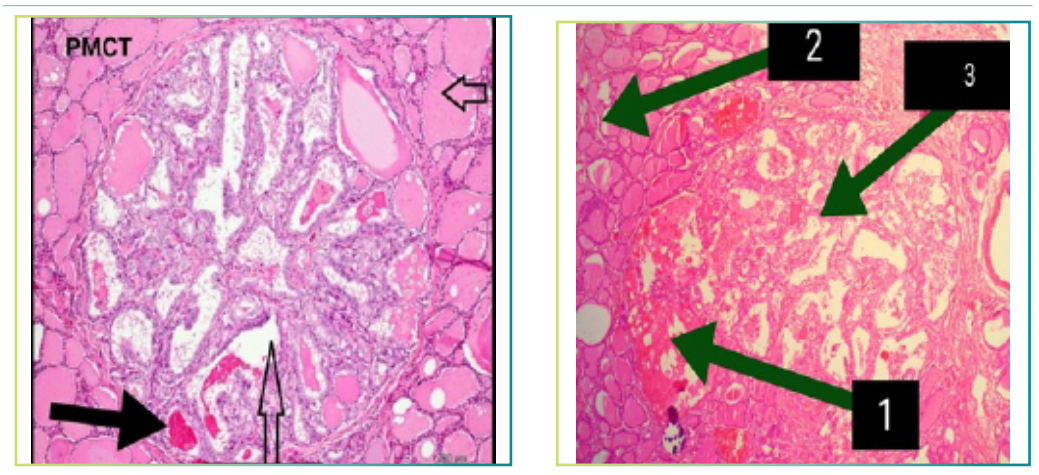

Figure 5. Grossly the Cut Surface of PMCT Showed Firm White Lesion (encircled) in the Center Clearly Circumscribed, and Foci of Hemorrhage (arrow), Fibrosis. No Invasion of the Capsule.

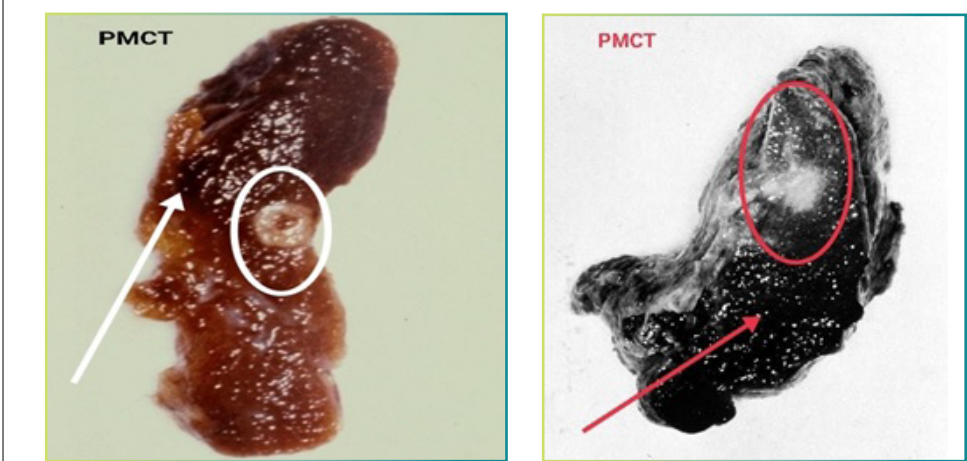

Figure 6. MNG Gross Grossly MNG had a Lobulated Appearance with a Variegated Cut Surface Showing Colloid Nodules, Cysts and Fibrosis Along with Areas of Hemorrhages (arrow) and Foci of Calcification



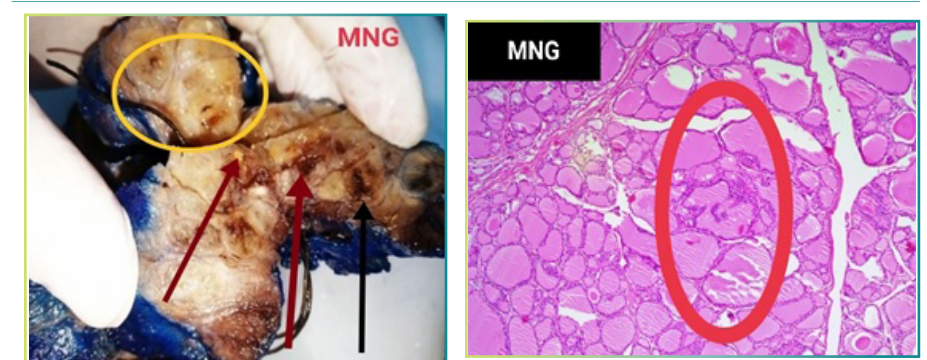

DISCUSSION

Multinodular goitre is an important thyroid dysfunction disorder which is related to hormonal imbalance. It is among the most common endocrine disorders which affects more than half a billion people. This disorder is said to be endemic if it affects more than 10% of a given population in an area. For non-endemic areas the annual incidence is almost 0.1% to 1.5% while prevalence remains to be 4-6%. Elderly females are said to have more cases of MNG than males. For endemic goiter, nodules appear early. But for sporadic forms, it appears later in life and the subjects may be unaware of it until late 50s.¹⁶ The nodular goiter, particularly multiple nodules involve a sound knowledge for diagnosis. The process involves a good physiological and medical knowledge with anatomical expertise for better surgical excisions considering pathological aspects in mind.¹⁷

Our study included MNG 28 (87.5%) cases followed by PMCT 2 (6.25%), papillary thyroid carcinoma (PTC) 1 and (3.12%) follicular adenoma 1 (3.12%). The results show a predominance of female patients in surgically resected MNGs with a relatively low incidence of neoplastic transformation.¹⁸ Our study reported two cases of PMCT and both were from different age groups, one was below 25-years and the other was 48-years.¹⁸ Mostly these carcinomas are considered as tumors of old age with a maximum being reported after 50-years. The results of our study are similar to what has been reported worldwide. A study with a considerable number of cases recorded that 65% of PMCT cases presented after the age of 45-years, while the rest i.e., 35% were below this age.⁹

One of the studies conducted at the National Cancer Institute (USA) evaluated 68,603 cases of PTC in a time period between 1973 and 2006 revealed that the incidence of PTC increased disproportionately in patients older than 45-years.¹¹ The number of PMCT also increased in all age groups and is most common among patients older than 45-years (43%).¹¹ Another study from Finland found the prevalence of PMT as 35.6% among 101 consecutive autopsies performed.¹⁹ However, other autopsy studies reported prevalence as low as 1% in a series of 300 autopsies performed.^{7,20} There are many autopsy series in the literature reporting PMT prevalence in between these two figures.^{21,22} This variation in the reported numbers of PMCT is probably in part due to different methods, histopathological criterias used in diagnosis and geographic factors. Incidental foci of PMCT found in a large percentage of patients after thyroidectomy for presumably benign thyroid conditions range from 2-24%.²³ Our study also has similar prevalence as these studies (6.4%).

Weight of the excised specimen holds much greater importance in the diagnosis of the disease. It has been observed that increase in weight of the excised specimen is directly proportional to the chances of development of malignancies. This study has a high mean of 206.31 ± 304.497 grams which is due to many outliers in the weight of the sample as shown in Figure 1. Because of these outliers it has now become difficult to correlate weight of specimens excised with neoplasms; however, generally it has been observed that heavy weight exhibits much more chances of thyroid malignancy. In a five-year study conducted at Spain on samples

of 301 patients it was shown that the regression coefficient was ($\beta=1.02$), showing a direct correlation of weight with malignancies of the thyroid.²⁴ A study from Greece for a period of 10-years where 2043 cases underwent thyroid surgeries evaluated the relationship of specimen weight with malignancy, the authors observed an Odds Ratio of 1.6, which means that the odds of complications are six times higher in patients having higher specimen weight.^{14,15} In both the studies the mean of the specimen weight were less than reported by this study which is due to few very heavy specimens excised in this study, where one specimen reached 1500 grams. All such samples have disturbed the overall mean of the specimen weight. Majority of the samples were in the range of 51-100 grams and both the compared studies have the means of specimen weight in the same range.

Papillary microcarcinoma of thyroid are usually found in small nodules and the tiny suspicious areas can be missed easily during gross examination. Worldwide studies have shown that many PMCTs occur in small nodules which can be potentially malignant. The same was observed in this study where both the cases of PMCT were in small nodules as compared to larger benign goiter. A study evaluating 900 cases of thyroidectomy specimens showed that maximum cases of PMCTs were found in smaller nodules as compared to PTC, which is similar to the results of our study.¹⁵

CONCLUSION

In thyroid excisions the weight of the excised specimen holds much great importance in determination/diagnosis of the disease. The risk of malignancy is higher in MNG compare to solitary nodules. The prevalence of PMCT are higher in smaller nodules is compare to PTC. Furthermore, the fact that our both PMCTs occurred in total thyroidectomy specimens cautions us for their prudent assessment both in gross and histopathological levels.

FINANCIAL DISCLOSURE

There are no financial supports.

ADDENDUM

Formalin fixation of fresh thyroidectomy specimen^{5,6,25-27}: The specimen was immersed in 10% buffered formalin in an already labeled wide-mouth transparent plastic container after thorough was with tap water. It was then labeled with main laboratory reception ID no. and data entry of the patient.

Processing of specimen conducted at surgical Histopathology lab of Department of Pathology PMC:

The specimen was then transported to histopathology section for: Departmental coding.

Data entry of the patient departmental registry.

Specimen is then shifted to gross specimen station for the following procedure.

Replacement of fresh 10% formalin after thorough wash with tap water and first stage of gross examination and other necessary procedures.

The specimen was kept in formalin for 24 hrs at room temperature for proper fixation. The initial gross examination data was recorded in predesigned proforma. Each thyroidectomy specimen was examined in detail for gross morphology. Representative tissue sections were taken from almost all suspicious areas and at 1cm interval from the specimen according to standard gross guidelines. The specimens were processed in an auto tissue processor for 24 hrs. Paraffin embedded blocks of each tissue was prepared and 4-5 micron thin sections were used for histologic examination after staining with conventional H/E method. Detailed histopathologic examination of each section was carried out and changes were noted on already designed proforma.

Hematoxylin and eosin (H & E) staining of specimens^{5,6,25-27}: Following is the method adopted for (H & E):

Removal wax: Two jars of xylol used for this purpose. In the first, the sections were kept for 1 to 2-minutes to dissolve the wax away. Residual wax was removed by transfer of sections to the next jar.^{1,2,8,9}

Hydration: After xylol the sections were passed through graded alcohols. First the sections were kept in absolute alcohol for one minute and then transferred to 90% alcohol for one-minute and last of all in 70% alcohol for the same time.

Staining: Regressive staining method was adopted in which acid alcohol is used for differentiation after keeping the sections in Hematoxylin for 5 to 7-minutes. After differentiation the sections were dipped in ammonia water until a bright blue tinge appeared. Next the sections were kept in eosin for 2 to 4-minutes which was used as a counter stained.

Dehydration: Again graded alcohol was used in the reverse order beginning from 70% to 90% alcohol in which the sections were kept for one to two-minutes and then transferred to absolute alcohol for 2 to 3-minutes.

Clearing: Two changes of xylol were used for 2 to 3-minutes each.

Mounting: A drop of Canada balsam was placed over a cover-slip and portion of the slide containing the section was gently pressed over it so that no air bubbles were trapped.

CONFLICT OF INTEREST

The authors declare that they have no conflicts of interest.

REFERENCES

- Christoph H. *Histological Typing of Thyroid Tumours*. Tokyo, Japan: Springer-Verlag Berlin Heidelberg; 2012.
- Haltaş H, Bayrak R, Yenidünya S, Yildirim U. Diagnostic value of cytokeratin 19, HBME-1, and galectin-3 immunostaining of cell block from fine-needle aspiration specimens in papillary carcinoma of the thyroid. *Turk J Med Sci*. 2013; 43(4): 625-630. doi: [10.3906/sag-1208-66](https://doi.org/10.3906/sag-1208-66)
- Bukhari U, Sadiq S, Kehar SI. Differential expression of CK 19 in follicular adenoma, well-differentiated tumour of uncertain malignant potential (WDT-UMP) and follicular variant of papillary carcinoma. *J Pak Med Assoc*. 2009; 59(1): 15-18.
- Shah SH, Muzaffar S, Soomro IN, Hasan SH. Morphological pattern and frequency of thyroid tumors. *J Pak Med Assoc*. 1999; 49(6): 131-133.
- Mulaudzi T, Ramdial P, Madiba T, Callaghan R. Thyroid carcinoma at King Edward VIII Hospital, Durban, South Africa. *East Afr Med J*. 2001; 78(5): 242-245. doi: [10.4314/eamj.v78i5.9046](https://doi.org/10.4314/eamj.v78i5.9046)
- Clayden EC. *Practical Section Cutting and Staining*. Edinburgh, Scotland: Churchill Livingstone; 1971.
- Bisi H, Fernandes VS, De Camargo RY, Koch L, Abdo AH, de Brito T. The prevalence of unsuspected thyroid pathology in 300 sequential autopsies, with special reference to the incidental carcinoma. *Cancer*. 1989; 64(9): 1888-1893. doi: [10.1002/1097-0142\(19891101\)64:9<1888::aid-cnrcr2820640922>3.0.co;2-c](https://doi.org/10.1002/1097-0142(19891101)64:9<1888::aid-cnrcr2820640922>3.0.co;2-c)
- Heba GM, Mohamed S, Nevine H, Huda F, Allah K. Outcome and prognostic factors of surgical and radioactive iodine treatment in micropapillary thyroid carcinoma. *J Am Sci*. 2017; 13(5).
- Nori LB, Sam MW. Papillary thyroid microcarcinoma: the significance of high risk features. *BMC Cancer*. 2017; 17(1): 142. doi: [10.1186/s12885-017-3120-0](https://doi.org/10.1186/s12885-017-3120-0)
- Fink A, Tomlinson G, Freeman JL, Rosen IB, Asa SL. Occult micropapillary carcinoma associated with benign follicular thyroid disease and unrelated thyroid neoplasms. *Mod Pathol*. 1996; 9(8): 816-820.
- Hughes DT, Haymart MR, Miller BS, Gauger PG, Doherty GM. The most commonly occurring papillary thyroid cancer in the United States is now a microcarcinoma in a patient older than 45 years. *Thyroid*. 2011; 21(3): 231-236. doi: [10.1089/thy.2010.0137](https://doi.org/10.1089/thy.2010.0137)
- Attaullah S, Haq BS, Muska M. Thyroid dysfunction in khyber pakhtunkhwa, Pakistan. *Pak J Med Sci*. 2016; 32(1): 111-115. doi: [10.12669/pjms.321.8476](https://doi.org/10.12669/pjms.321.8476)
- McConahey WM, Hay ID, Woolner LB, van Heerden JA, Taylor WF. Papillary thyroid cancer treated at the Mayo Clinic, 1946 through 1970: Initial manifestations, pathologic findings, therapy, and outcome. *Mayo Clin Proc*. 1986; 61(12): 978-996. doi: [10.1016/s0025-6196\(12\)62641-x](https://doi.org/10.1016/s0025-6196(12)62641-x)
- Karamanakos SN, Markou KB, Panagopoulos K, Karavias D, Vagianos CE, Scopa CD, et al. Complications and risk factors re-

lated to the extent of surgery in thyroidectomy. Results from 2,043 procedures. *Hormones (Athens)*. 2010; 9(4): 318-325. doi: [10.14310/horm.2002.1283](https://doi.org/10.14310/horm.2002.1283)

15. Hay ID, Hutchinson ME, Gonzalez-Losada T, McIver B, Rein-
alda ME, Grant CS, et al. Papillary thyroid microcarcinoma: a study
of 900 cases observed in a 60-year period. *Surgery*. 2008; 144(6):
980-988. doi: [10.1016/j.surg.2008.08.035](https://doi.org/10.1016/j.surg.2008.08.035)

16. Ameet KV, Awati SM. Multi-nodular goiter: Epidemiology, Eti-
ology. *Pathogenesis and Pathology*. 2015; 2(9): 152-156.

17. Sanjeeva KK, Chandra B, Balakrishna MA, Ramesh DB. Clini-
co-epidemiological study and treatment outcome of multinodular
goitre at a tertiary care hospital. *J Clin Diagn Res*. 2015; 9(6): PC22-
PC25. doi: [10.7860/JCDR/2015/12947.6098](https://doi.org/10.7860/JCDR/2015/12947.6098)

18. Shah JP. Thyroid carcinoma: Epidemiology, histology, and diag-
nosis. *Clin Adv Hematol Oncol*. 2015; 13(4 Suppl 4): 3-6.

19. Harach HR, Franssila KO, Wasenius VM. Occult papil-
lary carcinoma of the thyroid. A "normal" finding in Fin-
land. A systematic autopsy study. *Cancer*. 1985; 56(3):
531-538. doi: [10.1002/1097-0142\(19850801\)56:3<531::aid-
cncr2820560321>3.0.co;2-3](https://doi.org/10.1002/1097-0142(19850801)56:3<531::aid-cncr2820560321>3.0.co;2-3)

20. Komorowski RA, Hanson GA. Occult thyroid pathology in
the young adult: an autopsy study of 138 patients without clinical
thyroid disease. *Hum Pathol*. 1988; 19(6): 689-696. doi: [10.1016/
s0046-8177\(88\)80175-8](https://doi.org/10.1016/s0046-8177(88)80175-8)

21. Hernandez-Prera JC, Machado RA, Asa SL, Baloch Z, Faquin
WC, Ghossein R, et al. Pathologic reporting of tall-cell variant of
papillary thyroid cancer: Have we reached a consensus? *Thyroid*.
2017; 27(12): 1498-1504. doi: [10.1089/thy.2017.0280](https://doi.org/10.1089/thy.2017.0280)

22. Solares CA, Penalonzo MA, Xu M, Orellana E. Occult pap-
illary thyroid carcinoma in postmortem species: Prevalence at
autopsy. *Am J Otolaryngol*. 2005; 26(2): 87-90. doi: [10.1016/j.am-
joto.2004.08.003](https://doi.org/10.1016/j.am-joto.2004.08.003)

23. Tanriover O, Comunoglu N, Eren B, Comunoglu C, Turkmen
N, Dogan M, et al. Occult papillary thyroid carcinoma: prevalence
at autopsy in Turkish people. *Eur J Cancer Prev*. 2011; 20(4): 308-
312. doi: [10.1097/CEJ.0b013e32834473dc](https://doi.org/10.1097/CEJ.0b013e32834473dc)

24. Zambudio AR, Rodríguez J, Riquelme J, Soria T, Canteras M,
Parrilla P. Prospective study of postoperative complications after
total thyroidectomy for multinodular goiters by surgeons with ex-
perience in endocrine surgery. *Ann Surg*. 2004; 240(1): 18-25. doi:
[10.1097/01.sla.0000129357.58265.3c](https://doi.org/10.1097/01.sla.0000129357.58265.3c)

25. Hopwood D. Fixation and fixatives. In: Bancroft J, Stevens A,
eds. *Theory and Practice of Histological Techniques*. New York, USA:
Churchill Livingstone; 1996.

26. Carson FL. *Histotechnology*. 2nd ed. Chicago, USA: ASCP Press;
2007.

27. Winsor L. Tissue processing. In Woods A, Ellis R, eds. *Labora-
tory Histopathology*. New York, USA: Churchill Livingstone; 1994; 4.
2-1-4. 2-39.