

Letter to the Editor

Corresponding author

Francesca Prignano, MD

Department of Surgery and Translational
Medicine Section of Dermatology
University of Florence
Ospedale P.Palagi
viale Michelangelo 41
50125 Florence, Italy
Tel. 0039-055-6939624
E-mail: francesca.prignano@unifi.it

Volume 1 : Issue 1

Article Ref. #: 1000TCOJ1107

Article History

Received: February 15th, 2017

Accepted: March 8th, 2017

Published: March 8th, 2017

Citation

Lazzeri L, D'Errico A, Prignano F. Plaque psoriasis formation and body hair (re)growth: A common pathway activation? *Trichol Cosmetol Open J.* 2017; 1(1): 31-32. doi: [10.17140/TCOJ-1-107](https://doi.org/10.17140/TCOJ-1-107)

Copyright

©2017 Prignano F. This is an open access article distributed under the Creative Commons Attribution 4.0 International License (CC BY 4.0), which permits unrestricted use, distribution, and reproduction in any medium, provided the original work is properly cited.

Plaque Psoriasis Formation and Body Hair (Re)Growth: A Common Pathway Activation?

Linda Lazzeri, MD; Antonietta D'Errico, MD; Francesca Prignano, MD, PhD*

Department of Surgery and Translational Medicine - Section of Dermatology, University of Florence, Florence, Italy

To the Editor,

We report the case of a 39-year-old woman suffering from severe psoriasis over a long-term. In the past the patient had been treated with cyclosporin, methotrexate, adalimumab and with poor results and had reached a good control of the disease only upon treatment using ustekinumab. After 5 years of clinical remission biological therapy with ustekinumab was discontinued because the patient was planning a pregnancy. Shortly after, a sudden worsening of the skin condition was observed, with the development of new psoriatic plaques, especially on the lower limbs. In this occasion the patient noticed that body hair density was greatly increased in the new psoriatic plaques of the lower limbs (Figure 1). Due to the severity of psoriasis recurrence, after few weeks the patient decided to renounce pregnancy and therapy with ustekinumab was resumed. Psoriasis plaques resolution was observed in few weeks, and the hair of the lower limbs started to grow back homogeneously. The effect of psoriasis on hair growth is not known, and there have been reports of both loss of hair and increased hair density associated with psoriatic plaques. In 1972 Shuster et al¹ first described hair loss affecting both the scalp and the psoriatic plaques of the body, and coined the definition of psoriatic alopecia. According to their paper psoriatic alopecia could manifest itself as a generalized telogen effluvium, as scarring alopecia or, more commonly, as a decrease in hair density and thickness and an increased number of dystrophic bulbs in psoriatic plaques. These findings were confirmed by other studies, which found a higher proportion of telogen and catagen hairs² and a lower percentage of anagen hairs³ in lesional skin compared with healthy controls. Loss of visible hair in non-scalp psoriatic lesions was also observed by Rittiè et al.⁴ who recently suggested that a key role in this phenomenon could be due to a down-regulated expression of a cytokine-

Figure 1: Hair Body in a Psoriatic plaque of the Lower Limb.



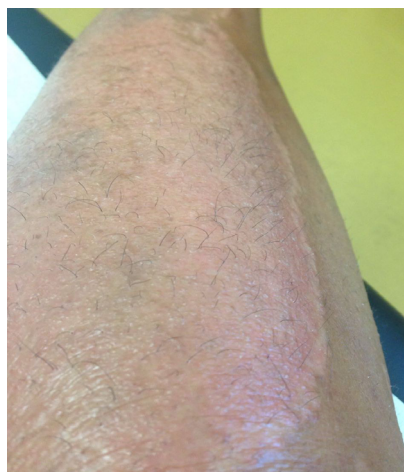

regulated set of sebaceous gland signature genes resulting in abnormal function and atrophy of sebaceous gland. On the other hand Sawan et al described a higher hair count in psoriatic areas of the scalp of 7 patients.⁵ The hypothesis that both epidermal lesion of psoriasis and proliferation of hair matrix keratinocytes during the anagen phase may share some activating mechanisms was first proposed by Paus et al. in 1988,⁶ who observed remarkable parallels between the Koebner phenomenon in psoriasis and wounding-induced anagen hair growth. Supporting this hypothesis, a study by Hampton et al⁷ showed that the suprabasal psoriatic epidermis had an increased level of nuclear β -catenin compared with uninvolved or normal skin. β -Catenin is a protein involved in the control of the hair cycle, and its expression is correlated with the induction of the anagen phase and the differentiation of stem cells. Transiently activating β -catenin signaling in adult mouse epidermis has been shown to induce growth of new hair follicles.⁸ Based on these findings, Sawan et al⁵ suggested that scalp psoriasis may result in an increased recruitment of stem cells and a switch-on entry in the anagen phase. However this theory is controversial, since, according to a recent research,⁹ some of the pro-inflammatory cytokines mainly involved in psoriasis pathogenesis such as interleukin-1, tumor necrosis factor- α , interferon- γ , and transforming growth factor- α are able to markedly induce Wnt5a expression. Overexpressed Wnt5a has been shown to suppress the expression and translocation of β -catenin during hair follicle regeneration. According to these data Wnt5a could suppress hair follicle regeneration by suppressing the activation of the canonical Wnt signaling pathway.^{10,11} In conclusion, the relationship between Wnt5a and β -catenin signaling in psoriasis and hair growth is still unclear. Current evidence suggests that a complex interplay between Wnt5a and β -catenin could regulate the pathogenesis of both these conditions.

CONFLICTS OF INTEREST

The authors declare that they have no conflicts of interest.

REFERENCES

1. Shuster S. Psoriatic alopecia. *Br J Dermatol*. 1972; 87: 73-77. doi: [10.1111/j.1365-2133.1972.tb05103.x](https://doi.org/10.1111/j.1365-2133.1972.tb05103.x)
2. Schoorl WJ, Van Baar HJ, Kerkhof PC. The hair root pattern in psoriasis of the scalp. *Acta Derm Venereol*. 1992; 72: 141-142. Web site. <http://europepmc.org/abstract/med/1350403>. Accessed February 14, 2017.
3. Kasumagić-Halilović E, Prohić A, Begović B. TrichoScan as a method to determine hair root pattern in patients with scalp psoriasis. *Acta Dermatovenerol Croat*. 2010;18: 146-150.
4. Rittié L, Tejasvi T, Harms PW, et al. Sebaceous gland atrophy in psoriasis: An explanation for psoriatic alopecia? *J Invest Dermatol*. 2016; 136(9): 1792-1800. doi: [10.1016/j.jid.2016.05.113](https://doi.org/10.1016/j.jid.2016.05.113)
5. Sawan S, Descamps V. Scalp psoriasis: A paradigm of “switch-on” mechanism to anagen hair growth? *Arch Dermatol*. 2008; 144(8): 1064-1066. doi: [10.1001/archdermatol.2008.2](https://doi.org/10.1001/archdermatol.2008.2)
6. Paus R, Link RE. The psoriatic epidermal lesion and anagen hair growth may share the same “switch-on” mechanism. *Yale J Biol Med*. 1988; 61(5): 467-476.
7. Hampton PJ, Ross OK, Reynolds NJ. Increased nuclear beta-catenin in suprabasal involved psoriatic epidermis. *Br J Dermatol*. 2007;157(6) 1168-1177. doi: [10.1111/j.1365-2133.2007.08195.x](https://doi.org/10.1111/j.1365-2133.2007.08195.x)
8. Lo Celso C, Prowse DM, Watt FM. Transient activation of beta-catenin signalling in adult mouse epidermis is sufficient to induce new hair follicles but continuous activation is required to maintain hair follicle tumours. *Development*. 2004; 131(8): 1787-1799. doi: [10.1242/dev.01052](https://doi.org/10.1242/dev.01052)
9. Gudjonsson JE, Johnston A, Stoll SW, et al. Evidence for altered Wnt signaling in psoriasis skin. *J Invest Dermatol*. 2010; 130: 1849-1859. doi: [10.1038/jid.2010.67](https://doi.org/10.1038/jid.2010.67)
10. Xing Y, Ma X, Guo H, Deng F, Yang J, Li Y. Wnt5a Suppresses β -catenin Signaling during Hair Follicle Regeneration. *Int J Med Sci*. 2016; 13: 603-610. doi: [10.7150/ijms.15571](https://doi.org/10.7150/ijms.15571)
11. Mikels AJ, Nusse R. Purified Wnt5a protein activates or inhibits beta-catenin-TCF signaling depending on receptor context. *PLoS Biol*. 2006; 4: e115. doi: [10.1371/journal.pbio.0040115](https://doi.org/10.1371/journal.pbio.0040115)