

Case Report

Corresponding author

Khalid Al Hawsawi, MD
Dermatology Consultant
Head of Dermatology
King Abdul Aziz Hospital
House#4148, Al-Takassosi District
Branch#6134, Unit#1
Makkah 24323, Saudi Arabia
Tel. 00966-555756499
Fax: 00966-25424449
E-mail: hawsawik2002@hotmail.com

Volume 1 : Issue 1

Article Ref. #: 1000DRMTOJ1106

Article History

Received: January 24th, 2016

Accepted: March 22nd, 2016

Published: March 22nd, 2016

Citation

Al Hawsawi K, Al Barnawi N, Hudairy R, Alaaldeen S, Malawi I. Phakomatosis pigmentovascularis: case report of type IIa. *Dermatol Open J*. 2016; 1(1): 19-21. doi: [10.17140/DRMTOJ-1-106](https://doi.org/10.17140/DRMTOJ-1-106)

Copyright

©2016 Al Hawsawi K. This is an open access article distributed under the Creative Commons Attribution 4.0 International License (CC BY 4.0), which permits unrestricted use, distribution, and reproduction in any medium, provided the original work is properly cited.

Phakomatosis Pigmentovascularis: Case Report of Type IIa

Khalid Al Hawsawi, MD^{1*}; Nouf Hassan Al Barnawi, MD²; Rawan Eid Hudairy, MD²; Samaher Ibrahim Alaaldeen, MD²; Ibtihal Abdulrhanan Malawi, MD²

¹*Dermatology Consultant, Head of Dermatology, Department, King Abdul Aziz Hospital, Makkah, Saudi Arabia*

²*Medical Student, Umm Al Qura University, Makkah, Saudi Arabia*

ABSTRACT

Phakomatosis Pigmentovascularis (PPV) is a rare sporadic developmental disorder characterized by coexistence of a cutaneous vascular malformation and pigmentary nevi. There are different classifications of PPV. When systemic involvement is there, a designation 'b' is used, whereas if no systemic involvement, a designation 'a' is used. Herein, we reported a 12 years old girl presented with a symptomatic persistent progressive skin lesions since birth. Systemic review and past medical history were all unremarkable. Skin examination revealed mixture of diffuse non-scaly, bleachable erythematous patches, greenish patches, and hypopigmented patches over her trunk. Ophthalmologist and neurologist consultations did not reveal any abnormalities. Based on the above clinical findings, the patient was diagnosed to have port-wine stains, Mongolian spots, and nevus anemicus. Constellation of these clinical findings without presence of extracutaneous manifestations made the diagnosis of PPV type IIa.

KEYWORDS: Phakomatosis; Pigmentovascularis.

INTRODUCTION

Phakomatosis Pigmentovascularis (PPV) is a rare sporadic developmental disorder characterized by coexistence of a cutaneous vascular malformation and pigmentary nevi. Traditionally, there are 4 types of PPV. However, later on a fifth type has been described.¹ Happle proposed a new classification of PPV composed of 4 types.¹ When there is systemic involvement, a designation 'b' is used, whereas if no systemic involvement, a designation 'a' is used. Systemic involvement is present in 50% of patients with PPV. The most common form of PPV is type II.¹⁻⁴

CASE REPORT

A 12-year-old girl presented with a symptomatic persistent skin lesions, since birth. The lesions were increasing in size in the first few years of life but later on became stable. She did not receive any treatment for the skin lesions. Systemic review and past medical history were all unremarkable. There was no similar case in the family and her parents are not consanguineous. Skin examination revealed mixture of non-scaly, bleachable erythematous patches, greenish patches, and hypopigmented patches over her trunk only (Figure 1). Ophthalmologist and neurologist evaluations did not reveal any abnormalities. Based on the above clinical findings, a diagnosis of port-wine stains, mongolian spots and nevus anemicus were made. Constellations of these clinical findings without presence of extracutaneous manifestations made the final diagnosis of PPV type IIa. Patient was reassured and put under periodic follow up.

DISCUSSION

The Greek word 'phakos' means birth mark or spot. Phakomatosis is a term mainly applied to genetically determined disease characterized by the presence of oculoneurocuta-



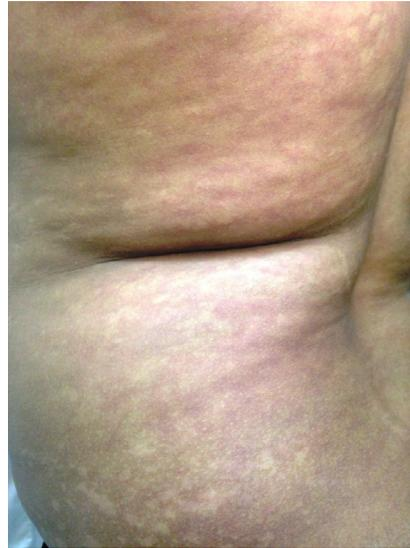

Figure 1: Mixture of diffuse non-scaly, bleachable erythematous patches, greenish patches, and hypopigmented patches over the trunk of the patient.

neous findings.⁴ PPV was first described by Ota and Hasegawa in 1947. In 1985, PPV was classified into 4 types (traditional classification). Recently a fifth type has been described. Table 1 shows these 5 types of PPV. A subtype 'a' was used if there is only cutaneous involvement and subtype 'b' if there are cutaneous and extra cutaneous manifestations. Table 2 shows the systemic associations with PPV.¹

Happle proposed a new simplified classification of PPV.³ Table 3 shows this new classification. In this classification, the distinction between cases that do or do not show extracutaneous anomalies is eliminated and the existence of type I. PPV is rejected on the argument that epidermal nevus never originates from pigmentary cells.¹

The dermal melanocytosis includes Mongolian spots, nevus of Ota or nevus of Ito.¹ The pathogenesis is not completely understood. PPV may reflect twin spotting phenomenon (didymosis) as a result of hypothetical allelic mutation presented as paired melanocytic and achromic macules or nevus vascularis mixtus.¹⁻⁴

The importance of periodic follow-up with ophthalmologist and neurologist should be emphasized, since systemic alterations can be evident with time, changing the classification and prognosis.^{5,6}

The cutaneous lesions of PPV are persistent. Pulsed dye laser for nevus flammeus and Q-switched ND-Yag laser for intradermal melanocytosis have been used with good outcome.⁷

CONFLICTS OF INTEREST

The authors have no conflicts of interest that are directly relevant to the content of this case report. No sources of funding were used to assist in preparation of this manuscript.

CONSENT STATEMENT

Informed consent has been taken from the patient for purpose of using patient's photographs for publication in print or on the internet.

Type	Vascular nevus	Pigmented nevus
I	Nevus flammeus	Epidermal nevus
II	Nevus flammeus	Dermal melanocytosis ± nevus anemicus
III	Nevus flammeus	Nevus spilus ± nevus anemicus
IV	Nevus flammeus	Dermal melanocytosis + nevus spilus ± nevus anemicus
V	Cutis marmorata telangiectatica congenita	Dermal melanocytosis
Unclassified		Other associations not included previously

Table 1: Classification of phakomatosis pigmentovascularis.

Cutaneous lesions	Vascular abnormalities	Neurologic abnormalities	Ocular alterations	Miscellaneous
<ul style="list-style-type: none"> Nevus anemicus Cafe`-au-lait spots Generalized vitiligo Triangular congenital alopecia 	<ul style="list-style-type: none"> Sturge-Weber Klippel-Trénaunay 	<ul style="list-style-type: none"> Seizures Cortical atrophy Arnold-Chiarri type I Bilateral deafness Idiopathic facial paralysis Hydrocephalia Diabetes insipidus Plexiform neurofibroma Delay in psychomotor development Electroencephalogram alterations 	<ul style="list-style-type: none"> Melanosis oculi Iris mammilations Iris hamartomas Glaucoma Prominent vessels in sclera Chronic edema in the cornea Pigmentary alterations in retina Pigmentary cataract 	<ul style="list-style-type: none"> Discrepancy in the length of extremities Scoliosis Spinal dysraphism Hemihypertrophy Syndactilia Macrocephalia Renal agenesis Renal angiomatosis Hepatosplenomegaly Pyogenic granuloma Cavernous hemangioma Umbilical hernia Hypoplasia of leg veins IgA deficit Hyper-IgE syndrome Eczemas Premature eruption of the teeth

Table 2: Systemic associations with PPV.

Type	Correspondence with traditional classification	Vascular nevus	Pigmented nevus
Cesioflammea	II	Nevus flammeus	Blue spots
Spilorosea	III	Nevus flammeus	Nevus spilus
Cesiomarmorata	V	Cutis marmorata telangiectatica congenita	Blue spot
Unclassifiable	IV	Nevus flammeus	Blue spot + nevus spilus

Table 3: New classification of PPV proposed by Happle (type I does not exist).³

REFERENCES

- Fernández-Guarino M, Boixeda P, de Las Heras E, Aboin S, García-Millán C, Olasolo PJ. Phakomatosis pigmentovascularis: clinical findings in 15 patients and review of the literature. *J Am Acad Dermatol.* 2008; 58(1): 88-93. doi: [10.1016/j.jaad.2007.08.012](https://doi.org/10.1016/j.jaad.2007.08.012)
- Okunola P, Ofovwe G, Abiodun M, Isah A, Ikubor J. Phakomatosis pigmentovascularis type IIb in association with external hydrocephalus. *BMJ Case Rep.* 2012; pii: bcr1220115432. doi: [10.1136/bcr.12.2011.5432](https://doi.org/10.1136/bcr.12.2011.5432)
- Happle R. Phakomatosis pigmentovascularis revisited and reclassified. *Arch Dermatol.* 2005; 141(3): 385-388. doi: [10.1001/archpedi.161.4.356](https://doi.org/10.1001/archpedi.161.4.356)
- Enjolras O, Mulliken JB. Vascular tumors and vascular malformations (new issues). *Adv Dermatol.* 1997; 13: 375-423.
- Hall B, Cadle RG, Morrill-Cornelius SM, Bay CA. Phakomatosis pigmentovascularis: implications for severity with special reference to mongolian spots associated with sturge-weber and klippel-trenaunay syndromes. *Am J Med Genet A.* 2007; 146A(24): 3047-3053. doi: [10.1002/ajmg.a.31970](https://doi.org/10.1002/ajmg.a.31970)
- Rasi A, Tabaie M, Hassannejad H. Phakomatosis pigmentovascularis type IIa: a case report. *Iran J Dermatol.* 2012; 15(60): 62-65.
- Adachi K, Togashi S, Sasaki K, Sekido M. Laser therapy treatment of phakomatosis pigmentovascularis type II: two case reports. *J Med Case Rep.* 2013; 7: 55. doi: [10.1186/1752-1947-7-55](https://doi.org/10.1186/1752-1947-7-55)